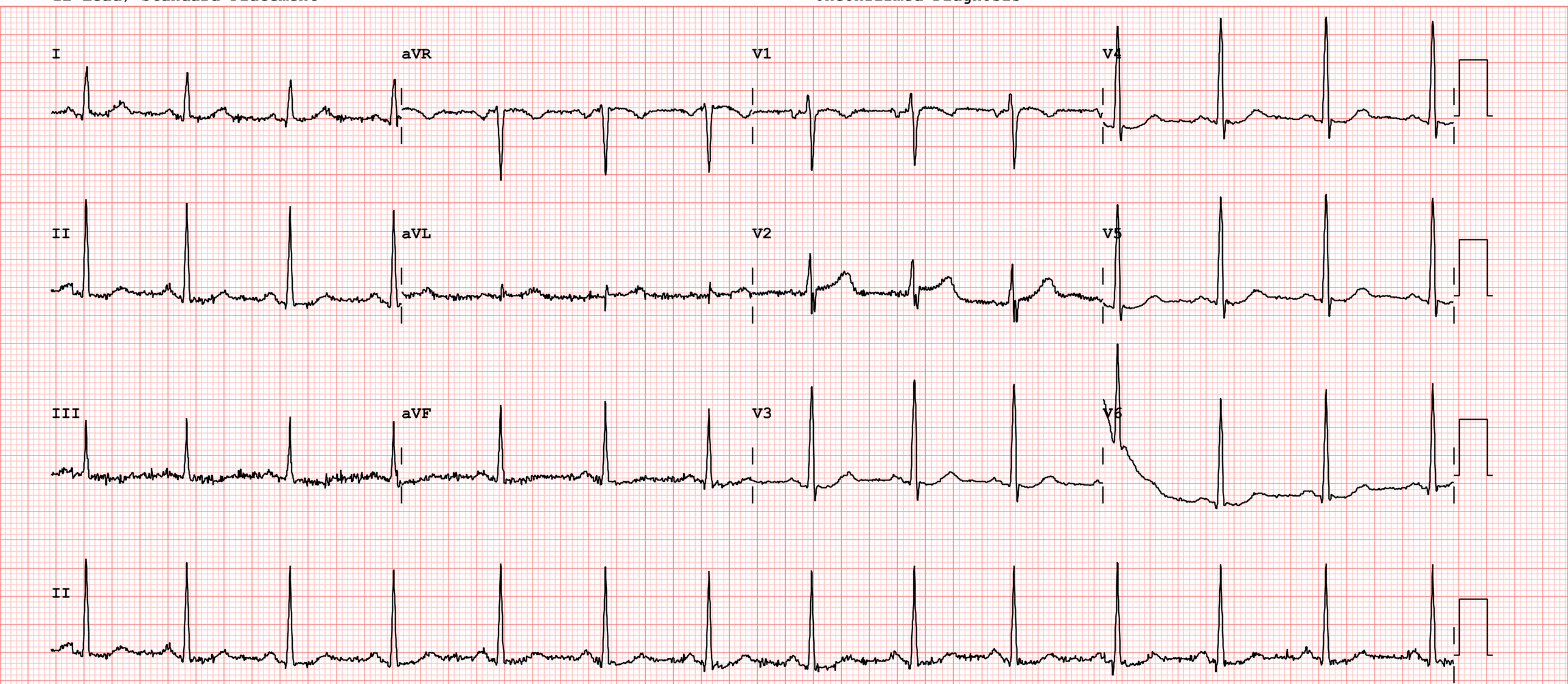
TERATI RAVINDARREDDY 26/12/2020 11:02:19

56 Years Male SRINIVASA HEART CENTRE,HNK,WGL.

Rate	81	. SINUS RHYTHM.....normal P axis, V-rate 50- 99
RR	741	. POSTERIOR INFARCT, OLD.....prom R T, V1-V3 or Q >40mS, V7-V9
PR	148	. BORDERLINE REPOLARIZATION ABNORMALITY.....ST dep & abnormal T
QRSD	106	. BASELINE WANDER IN LEAD(S) V6
QT	388	
QTcB	451	
QTcF	429	
--AXIS--		
P	58	
QRS	57	
T	0	

- ABNORMAL ECG -

12 Lead; Standard Placement Unconfirmed Diagnosis



Device: Speed: 25 mm/sec Limb: 10 mm/mV Chest: 10.0 mm/mV F 60~ 0.15-150 Hz 100B CL P?